

Journal of Nephropathology



Chromophobe renal cell carcinoma with clear cell features; a case report with review of literature

Anjum Ara¹, Shagufta Shahin², Kafil Akhtar², Shahid A Siddiqui³, Mohammad Saleem^{1*}

¹Department of General Pathology, Faculty of Dentistry, Jamia Millia Islamia, New Delhi, India

²Department of Pathology, Jawahar Lal Nehru Medical College, Aligarh Muslim University, Aligarh, India

³Department of Radiotherapy, Jawahar Lal Nehru Medical College, Aligarh Muslim University, Aligarh, India

ARTICLE INFO

Article type:
Case Report

Article history:
Received: 5 March 2020
Accepted: 12 November 2020
Published online: 5 December 2020

Keywords:
Carcinoma, Chromophobe, Clear cell, Renal, Nephrectomy

ABSTRACT

Renal cell carcinoma (RCC) accounts for 3.0% of all malignant lesions of the human body. The World Health Organization (WHO) has classified renal malignant epithelial tumors as-clear cell, papillary, chromophobe and collecting duct RCCs and benign tumors as oncocytoma and angiomyolipoma. Chromophobe RCC is a distinct and rare variant of RCC. It shows equal preponderance in males and females and most commonly presents in the 6th decade of life. Because of overlapping clinical and microscopic features in different variants of RCC and considering the significant implications of the subtypes in the prognosis and treatment of these tumors, the histological classification of RCCs is extremely important. Here we report a case of a 56-year-old male, who presented with urinary complaints of hematuria, and was diagnosed as chromophobe RCC with clear cell features on histopathology and radiographic imaging.

Implication for health policy/practice/research/medical education:

Considering the significant implications of the subtypes in the prognosis and treatment, the histological classification of renal cell carcinomas (RCCs) is extremely important. Subtypes of RCC have overlapping clinical and histological features. The practicing histopathologists should be well aware of different subtypes of RCC to make the accurate diagnosis for better treatment outcome.

Please cite this paper as: Ara A, Shahin S, Akhtar K, Siddiqui SA, Saleem M. Chromophobe renal cell carcinoma with clear cell features; a case report with review of literature. J Nephropathol. 2021;10(3):e34. DOI: 10.34172/jnp.2021.34.

Introduction

Renal cell carcinomas (RCCs) are the seventh most common histological type of cancer in the western world and have shown an increasing prevalence (1,2). The incidence of clear cell RCC (70-90%), papillary RCC (10%-15%) and chromophobe RCC is 3-5%, based on 2016 WHO classification of renal tumors (3). Chromophobe RCC is presumably derived from the intercalated cells of the collecting duct system. Chromophobe RCC is a rare variant of RCC but it presents at an earlier stage and has a better prognosis than conventional RCC. Chromophobe RCC was first described in 1985 by Thoenes et al (4). Most commonly, the tumor is identified accidentally on imaging and rarely due to urological symptoms. Here we present a case of a 56-year-old male, who presented with urinary complaints of hematuria and was diagnosed

as chromophobe RCC with predominating clear cell features.

Case Report

A 56-year-old male presented to the surgery outpatient department with chief complaint of hematuria for the last three months. There was no history of fever, pain abdomen, weight loss, hypertension or any other systemic chronic illness. Family history of renal carcinoma was not significant. On physical examination the abdomen was soft, painless with no evidence of any peritoneal mass lesion. The routine hematological and biochemical tests were within normal limits. The abdominal ultrasound revealed a solid mass on the left renal pole. CT scan was performed, which showed a left solid homogenous renal tumor of 5×4 cm in size.

*Corresponding author: Mohammad Saleem;
Email: msaleem1@jmi.ac.in

The patient was operated and the nephrectomy specimen was sent for histopathology. Grossly, the tumor was 5×5 cm in size, light brown to tan in color, well-circumscribed, solid with cystic areas, soft to firm in consistency with smooth outer surface. On microscopic examination, characteristic nesting arrangement of the tumor cells was seen. The tumor cells had sharply defined borders and abundant pale granular to acidophilic cytoplasm with perinuclear clearing. Foci of large polygonal cells with abundant dense eosinophilic cytoplasm were also seen at places (Figures 1A and 1B). Immunoeexpression of chromophobe RCC component showed diffuse cytoplasmic positivity for CK7 (Figure 2A) and the clear cell foci showed CD10 membranous positivity (Figure 2B). Our patient was administered immunotherapy, (Soratinib 400 mg twice daily) and is doing well after 12 months postoperative follow up period.

Discussion

According to the 2016 WHO classification of renal tumors; several histological RCC subtypes are recognized. The most common subtype of RCC is clear cell (75%-90%), followed by papillary (10%-15%), chromophobe (3-5%) (3,5).

Chromophobe RCC usually presents in the 6th decade of life with equal preponderance in both genders (6,7). Our patient was 56 years of age. Most patients are diagnosed in stages 1 and 2 (8,9). Renal vein invasion is seen in only

5.0% of cases (7). As this neoplasm is silent in nature, the clinical symptoms of chromophobe RCC are rare. The triad of hematuria, abdominal or lower back pain and flank mass is present in a small percentage of patients with chromophobe RCC (6,7). Our patient presented with complaints of gross hematuria with no other clinical signs and symptoms. In the advanced stage of this neoplasm, pyrexia, cachexia and weight loss can also be seen (9,10).

Microscopically there are three different variants of chromophobe RCC. First, the classic type, which has more than 80.0% pale cells, is associated with necrosis and sarcomatoid changes potentiating infiltrative growth and metastases. Second, the eosinophilic variant, which consists of more than 80.0% eosinophilic cells, with nested, alveolar or sheet-like architecture with granular eosinophilic cytoplasm, perinuclear clearing and peripheral accentuation of cytoplasm. The third variant is mixed (9,10). In our case, histopathology showed nests of tumor cells with abundant pale granular to acidophilic cytoplasm and perinuclear clearing. Foci of large polygonal cells with abundant dense eosinophilic cytoplasm were also seen.

Of these three types of chromophobe RCC, usually the classic type arises as a diagnostic possibility when dealing with a renal tumor with cytoplasmic clarity. The perinuclear cytoplasmic clearing seen in chromophobe RCC is due to the presence of numerous 160 to 300 nm cytoplasmic vesicles that displace the remaining organelles to the periphery of the cell (9,10). The typical growth pattern of sheets of cells separated by incomplete vascular septae in chromophobe RCCs can be a useful finding in distinguishing these tumors from classic RCCs, which classically have thin blood vessels that completely envelope nests of tumor cells (8-10).

Imaging studies show that chromophobe carcinomas tend to be more homogeneous than clear cell carcinomas (10,11). These lesions are hypovascular and less intense than the clear cell variant of RCC. In our case, USG revealed a huge renal mass and CT scan showed a left solid homogeneous renal tumor of 5 × 4 cm in size.

The differential diagnosis of eosinophilic neoplasms includes chromophobe RCC, oncocytoma, oncocytosis, hybrid oncocytic/chromophobe tumor of Birt-Hogg-Dubé syndrome, tubulocystic carcinoma, papillary RCC, clear-cell RCC with predominant eosinophilic cell morphology, follicular thyroid-like RCC, hereditary leiomyomatosis-associated RCC, rhabdoid RCC, epithelioid angiomyolipoma, and unclassified RCC. In our case, uniform eosinophilic cuboidal cells grew tubally and nuclei were centrally located and round which suggests oncocytoma as first diagnosis, but findings like perinuclear halo, raisinoid nuclei and binucleation differentiate chromophobe RCC from oncocytoma. The routine hematoxylin and eosin (H&E) stain is

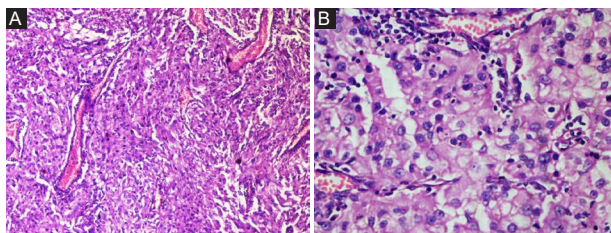

Figure 1. (A) Photomicrograph shows nesting arrangement of the tumor cells, with sharply defined cell borders and abundant pale granular to acidophilic cytoplasm with perinuclear clearing. Foci of large polygonal cells with abundant dense eosinophilic cytoplasm also seen at places (H&E 10×). (B) High power of Figure A.

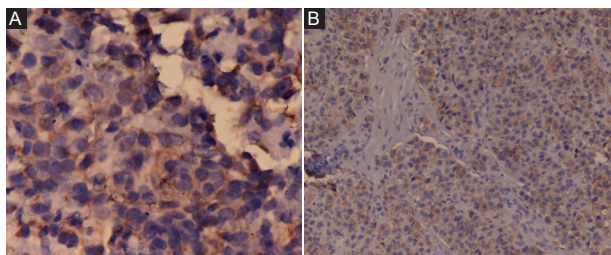

Figure 2. (A) Immunoeexpression of chromophobe RCC component showed diffuse cytoplasmic positivity for CK7 IHC (×40). (B) On Immunoeexpression, the clear cell foci showed CD 10 membranous positivity (IHC CD10, ×10).

usually sufficient to identify histopathological subtype of RCC, but it becomes difficult to differentiate between chromophobe RCC, oncocytoma and clear cell RCC, when the tumor cells have eosinophilic cytoplasm. Hence, various markers and ultra-structural methods are required to reach an accurate diagnosis. Chromophobe tumor cells show a strong positive reactivity for CK7, CK8, CD117 (c-kit) and EMA with negative reaction for CD10, inhibin and vimentin in immunohistochemical (IHC) study (12). These IHC markers help to arrive at a correct diagnosis and determine the prognosis of the patient. In our case, chromophobe RCC component showed diffuse cytoplasmic positivity for CK7 and the clear cell foci was CD10 membranous positive.

Surgery is the main modality of treatment for chromophobe RCC. Till now, there are no standard guidelines of chemotherapeutic treatment for advanced chromophobe RCC (13,14). Various studies on patients have shown that mTOR inhibitors, c-Kit inhibitors and tyrosine kinase inhibitors are the treatment choices for advanced chromophobe RCC (15,16). Our patient was operated with total nephrectomy and presently under immunotherapy of sorafenib, 400 mg twice daily.

Chromophobe RCC has good prognosis and survival rates. The detection of cancer disease at an early stage is the main factor for good prognosis. Incidence of metastatic disease is observed in up to 7.0% of cases in the liver and lung (16). Median survival with metastases in chromophobe RCC is 29 months (17). Our patient is doing well after 12 months postoperative follow up period.

Conclusion

The histological sub-typing of RCCs is of utmost importance, considering the significant prognostic and therapeutic implications of its histological variety. As the prognosis of chromophobe RCC depends upon early detection and typing of the RCC, hence the accurate microscopic examination of nephrectomy specimens is mandatory. Further research and prospective studies about chromophobe RCC can improve treatment outcome and survival.

Authors' contribution

AA, SS and MS drafted the initial manuscript which was modified by KA. Literature review was performed by AA and KA. Microscopy findings were provided by KA and SS. Additional insight was provided by ShAS. All authors have reviewed and agreed on the final version of this manuscript prior to submission.

Conflicts of interest

The authors declare no conflict of interest.

Ethical considerations

Ethical issues including plagiarism, double publication, and redundancy have been completely observed by the authors. The patient gave the consent for publication.

Funding/Support

None.

References

1. Jemal A, Siegel R, Ward E. Cancer statistics, 2008. *CA Cancer J Clin.* 2008;58:71-96. doi: 10.3322/CA.2007.0010.
2. Ljungberg B, Campbell SC, Cho HY. The epidemiology of renal cell carcinoma. *Eur Urol.* 2011;60:615-621. doi: 10.1016/j.eururo.2011.06.049.
3. International Agency for Research on Cancer. WHO classification of tumours of the urinary system and male genital organs (IARC WHO classification of tumours), 4th ed. Lyon: WHO/IARC Press; 2016.
4. Thoenes W, Storkel S, Rumpelt HJ. Human chromophobe cell renal carcinoma. *Virchows Arch B Cell Pathol Incl Mol Pathol.* 1985;48:207-17. doi: 10.1007/BF02890129.
5. Warren AY, Harrison D. WHO/ISUP classification, grading and pathological staging of renal cell carcinoma: standards and controversies. *World J Urol.* 2018;36:1913-26. doi: 10.1007/s00345-018-2447-8.
6. Lee WK, Byun SS, Kim HH, Rha KH, Hwang TK, Sung GT, et al. Characteristics and prognosis of chromophobe non-metastatic renal cell carcinoma: a multicenter study. *Inter J Urol.* 2010;17:898-904. doi: 10.1111/j.1442-2042.2010.02630.x.
7. Amin MB, Paner GP, Alvarado-Cabrero I, Young AN, Stricker HJ, Lyles RH et al. Chromophobe renal cell carcinoma: histomorphologic characteristics and evaluation of conventional pathologic prognostic parameters in 145 cases. *Am J Surg Pathol.* 2018;32:1822-34. doi: 10.1097/PAS.0b013e3181831e68.
8. Abrahams NA, MacLennan GT, Khoury JD, Ormsby AH, Tamboli P, Doglioni C, et al. Chromophobe renal cell carcinoma: a comparative study of histological, immunohistochemical and ultrastructural features using high throughput tissue microarray. *Histopathology.* 2004;45(6):593-602. doi: 10.1111/j.1365-2559.2004.02003.x
9. Przybycin CG, Cronin AM, Darvishian F, Gopalan A, Al-Ahmadie HA, Fine SW, et al. Chromophobe renal cell carcinoma: a clinicopathologic study of 203 tumors in 200 patients with primary resection at a single institution. *Am J Surg Pathol.* 2011;35:962-70. doi: 10.1097/PAS.0b013e31821a455d.
10. Catalano C, Fraioli F, Laghi A, Napoli A, Pediconi F, Danti M, Nardis P, and Passariello R. High-resolution multidetector CT in the preoperative evaluation of patients with renal cell carcinoma. *Am J Roentgenol.* 2003;180:1271-7. doi: 10.2214/ajr.180.5.1801271
11. Vargas HA, Chaim J, Lefkowitz RA. Renal cortical tumors: use of multiphasic contrast-enhanced MR imaging to differentiate benign and malignant histologic

- subtypes. *Radiology*. 2012;264(3):779-88. doi: 10.1148/radiol.12110746.
12. Kuroda N, Toi M, Hiroi M, Enzan H. Review of chromophobe renal cell carcinoma with focus on clinical and pathobiological aspects. *Histol Histopathol*. 2003; 18(1): 165–71.
13. Larkin JMG, Fisher RA, Pickering LM. Chromophobe renal cell carcinoma with prolonged response to sequential sunitinib and everolimus. *J Clin Oncol* 2011;29:241-2. doi: 10.1200/JCO.2010.33.4375.
14. Klatte T, Han KR, Said JW, Böhm M, Allhoff EP, Kabbavar FF, et al. Pathobiology and prognosis of chromophobe renal cell carcinoma. *Urol Oncol*. 2008;26(6):604-9. doi: 10.1016/j.urolonc.2007.07.015.
15. Choueiri TK, Plantade A, Elson P, Negrier S, Ravaud A, Oudard S, et al. Efficacy of sunitinib and sorafenib in metastatic papillary and chromophobe renal cell carcinoma. *J Clin Oncol*. 2008;26(1):127-31. doi: 10.1200/JCO.2007.13.3223.
16. Zardavas D, Meisel A, Samaras P, Knuth A, Renner C, Pestalozzi BC, et al. Temsirolimus is highly effective as third-line treatment in chromophobe renal cell cancer. *Case Rep Oncol* 2011;4:16-18. doi: 10.1159/000323804
17. Vera-Badillo FE, Conde E, Duran I. Chromophobe renal cell carcinoma: a review of an uncommon entity. *Int J Urol*. 2012; 19(10): 894-900. doi: 10.1111/j.1442-2042.2012.03079.x.

Copyright © 2021 The Author(s); Published by Society of Diabetic Nephropathy Prevention. This is an open-access article distributed under the terms of the Creative Commons Attribution License (<http://creativecommons.org/licenses/by/4.0>), which permits unrestricted use, distribution, and reproduction in any medium, provided the original work is properly cited.