

# Journal of Nephrologist



## Clinicopathological study of pigment induced nephropathy; a retrospective study

Ranjana Shashidhar Ranade<sup>1</sup>, Atul Desai<sup>2</sup>, Mahabaleshwar Harikrishna Mayya<sup>3</sup>, Sanjay Timmanagouda Patil<sup>2</sup>, Hephzibah Rani<sup>1</sup>, Manjunath Revanasiddappa<sup>2\*</sup>

<sup>1</sup>Department of Pathology, SDM College of Medical Sciences and Hospital, Shri Dharmasthala Manjunatheshwara University, Dharwad, Karnataka, India

<sup>2</sup>Department of Nephrology, SDM College of Medical Sciences and Hospital, Shri Dharmasthala Manjunatheshwara University, Dharwad, Karnataka, India

<sup>3</sup>Department of Nephrology, Karnataka Institute of Medical Sciences, Hubballi, Karnataka, India

### ARTICLE INFO

*Article type:*  
Original Article

*Article history:*  
Received: 24 March 2022  
Accepted: 27 May 2022  
Published online: 31 May 2022

*Keywords:*  
Pigment induced nephropathy  
Rhabdomyolysis  
Hemolysis  
Myoglobinuria  
Creatine phosphokinase  
Intravascular hemolysis

### ABSTRACT

**Introduction:** Rhabdomyolysis and hemolysis cause pigment nephropathy that progresses to chronic kidney disease (CKD) requiring hemodialysis in some patients. As this is a significant financial burden, understanding the etiologies and renal biopsy findings aids in timely diagnosis and optimizing outcomes.

**Objectives:** We analyzed the etiology, clinicopathological features, and renal outcome of seventeen patients with pigment nephropathy.

**Patients and Methods:** This retrospective study was conducted from 2018 to 2021. Data on detailed clinical history, laboratory parameters, renal biopsy records and the renal outcome was collected.

**Results:** Among seventeen patients with pigment nephropathy, the etiology was rhabdomyolysis in 15 patients and hemolysis in two patients. Oliguria was the most common clinical presentation, and all patients presented with acute kidney injury (AKI). Renal biopsy revealed reddish beaded granule and vermiform-like casts in 10, brownish casts with intra-tubular hemosiderin in three, and granular and calcific casts in two patients each. While fourteen patients recovered to normal renal function within three months, one progressed to stage 5 CKD, one had stage 2 CKD, and one died.

**Conclusion:** In most patients, clinical history did not reveal a direct diagnosis of rhabdomyolysis, and hence one must remain vigilant even in the absence of the classical triad of symptoms.

### Implication for health policy/practice/research/medical education:

In a retrospective study, we analyzed the etiology, clinicopathological features and renal outcome of seventeen patients with pigment nephropathy. Our results suggest that mortality is significantly lower in our series compared to other series. It also adds to the literature that early diagnosis and intense follow-up can help complete renal function recovery in most patients with pigment-induced nephropathy.

**Please cite this paper as:** Ranade RS, Desai A, Mayya MH, Patil ST, Rani H, Revanasiddappa M. Clinicopathological study of pigment induced nephropathy; a retrospective study. J Nephrologist. 2022;x(x):e17362. DOI: 10.34172/jnp.2022.17362.

### Introduction

Pigment-induced nephropathy leads to a rapid reduction in kidney function due to the deposition of endogenous heme-containing proteins: myoglobin and hemoglobin. Following glomerular filtration, these pigments get absorbed by the proximal convoluted tubule and cause tubular obstruction, renal vasoconstriction, and increased oxidative stress, resulting in acute renal failure (1). Prognosis is dependent on etiological factors, with a few patients progressing to chronic kidney disease (CKD) (2). Hence,

a thorough knowledge of etiological and histopathological factors supported by immunohistochemistry is required for correct diagnosis.

### Objectives

There are few studies on clinical profile and the outcome in patients with pigment-induced nephropathy; we sought to analyze the clinicopathological characteristics and renal outcome in such cases.

\*Corresponding author: Manjunath Revanasiddappa,  
Email: doc.r.manjunath@gmail.com, nephrology@sdmmedicalcollege.org

## Patients and Methods

### Study design

We conducted a retrospective study from January 2018 to June 2021. After an ethical clearance from the institutional ethics committee, the renal biopsy register and records were reviewed, and patients with pigment-induced nephropathy were included in the study. Patients with primary glomerular diseases, inadequate renal biopsies, cases without myoglobin immunohistochemistry, and those lost to follow-up within three months of the initial biopsy were excluded. A total of seventeen patients were identified in the study period. Detailed clinical history for various hemolysis or rhabdomyolysis causing aetiologies - recent trauma, exertion, seizures, infections, and alcohol/medications intake was obtained from medical records. Additionally, serum creatinine levels (at hospitalization and every follow-up), urine protein, and spot urine protein: creatinine ratios were retrieved. Plasma hemoglobin concentration, fragmented red cells, reticulocyte count, serum lactate dehydrogenase levels, and serum creatine phosphokinase (CPK) were noted.

Renal biopsies were stained with hematoxylin and eosin, periodic acid Schiff (PAS), Masson's trichrome, and periodic acid silver methenamine and reviewed separately by two renal pathologists. Accordingly, glomeruli, tubules, and interstitial and vascular compartments were studied for pathologic changes. The acute tubular injury was graded as mild, moderate, and severe, depending on the percentage of tubules affected. Cases with reddish-brown/granular casts, intra-tubular hemosiderin, and vermiform casts were stained with Perl's Prussian blue (PPB), resulting in blue granular staining of the tubular cytoplasm. Even the intra-tubular casts stained blue, indicating positivity.

Myoglobin immunohistochemistry (PathnSitu, rabbit

monoclonal antibody, CA84566 USA) was conducted in all cases. The degree of positivity to myoglobin was assessed as 1+ for 1-10 positive casts, 2+ for 10-15 casts, and 3+ to 4+ for more than 20 casts (3). Positive controls (skeletal muscle) and negative controls were used in all batches. Direct immunofluorescence for a panel of antisera containing IgG, IgA, IgM, C3, C1q, kappa, and lambda (FITC-conjugated rabbit antihuman antisera manufactured by DAKO from Denmark) was performed in all cases.

### Statistical analysis

The data were entered in excel sheets with an exclusive code assigned to all non-available/not reported data. Statistical analysis was done using IBM SPSS version 25. Continuous variables were expressed as mean and standard deviations if normally distributed and median with an interquartile range for non-normally distributed. Categorical variables were expressed as frequencies and percentages.

### Results

Nine patients were males and eight females. Age ranged from 13 to 61 years (mean; 39 years). Fifteen patients (88%) showed rhabdomyolysis due to drugs (9 cases), trauma (3 cases), malignant hyperthermia (2 cases), and sepsis (one case). Two patients showed hemolysis due to paroxysmal nocturnal hemoglobinuria (PNH) and long-term warfarin therapy superimposed on a prosthetic heart valve (Table 1).

All patients presented with oliguria (100%) and had acute kidney injury (AKI). Serum creatinine ranged from 4.21-16.5 mg/dL, with about half showing proteinuria. A direct suggestion of pigment nephropathy was found in only two patients (one patient with HIV treatment and

**Table 1.** Demographic parameters and etiologic factors

Case no	Age	Gender	Clinical diagnosis	Etiologic factors
1	29	F	AKI III	Sepsis
2	40	F	AKI III	Drug induced (Rifampicin)
3	58	M	AKI III	Drug induced (Tenofovir)
4	19	F	AKI III	Malignant hyperthermia
5	55	M	AKI III	Drug induced (Homeopathy)
6	30	F	AKI III	Drug induced
7	20	M	AKI III	Trauma-heavy exercise
8	50	F	AKI III	Drug induced (Ayurvedic)
9	25	F	AKI III	Drug induced (Rifampicin)
10	13	M	AKI III	Lathi charge by police
11	48	F	AKI III	Trauma
12	61	M	AKI III	Drug induced (Tenofovir)
13	23	M	AKI III	Malignant hyperthermia
14	22	M	AKI III	Crab bite
15	48	M	AKI III	Drug induced (Warfarin induced)
16	28	M	AKI III	PNH
17	48	F	AKI III	Drug induced (Tenofovir)

AKI, acute kidney injury stage III; PNH, Paroxysmal nocturnal hemoglobinuria.

another with haemolytic anemia). Urine examination for myoglobin was available in three of fifteen patients with rhabdomyolysis. However, only one showed the presence of myoglobin.

The average number of glomeruli was 12, with the number of obsolete glomeruli ranging between 1 and 5. Glomerular morphology was normal in all cases. Dilated tubular lumen, simplification of lining epithelium, loss of brush border, and cytoplasmic vacuolation were noted in all the biopsies (Table 2).

On light microscopy, casts were stained dark pink to

**Table 2.** Renal biopsy findings

Biopsy finding	No. of cases , n (%)
Average number of glomeruli; range	12 ; 1-28
Cases with obsolete glomeruli	4 (23%)
Reddish beaded granule like casts, vermiform casts	10 (76%)
Brownish casts, intratubular hemosiderin	3 (17%)
Granular casts	2 (11%)
Calcific casts	2 (11%)
Severe ATI	9 (52%)
Moderate ATI	8 (47%)
Eosinophils in interstitium	10 (58%)
Neutrophils in interstitium	5 (29%)
IFTA	
Nil	3 (17.5%)
Minimal	13 (76.5%)
Moderate	1 (6%)

ATI, acute tubular Injury; IFTA, interstitial fibrosis and tubular atrophy

bright red with PAS, bright red with Masson's trichrome, and brown to black with methenamine silver (Figure 1). There was neither a fractured appearance of casts nor a giant cell reaction around the casts. Casts did not show light chain restriction with direct immunofluorescence. There were no immunoglobulin deposits and complements in glomeruli or along tubular basement membrane in all cases. Electron microscopy was not performed in any of the cases.

Atypical casts were positive for myoglobin in fifteen patients, grade 1+ in fourteen cases (93%) and grade 2+ in one case (7%). Myoglobin staining was solid, mainly within the proximal tubular lumina. Two cases revealed intra-epithelial staining and positivity within the detached cells of the tubular lumen too.

In two cases, atypical casts and intra-tubular hemosiderin revealed positivity with PPB. In both cases, myoglobin was absent in the atypical casts. Immunohistochemistry (IHC) for hemoglobin was not conducted due to financial constraints.

While fourteen patients recovered and attained baseline creatinine (0.8-1.3 mg/dL) within three months of the onset of illness, one patient with concurrent diabetic kidney disease class III and moderate interstitial fibrosis and tubular atrophy (IFTA), progressed to stage 5 CKD with dialysis dependence over subsequent six months. Another patient with tenofovir-induced AKI III recovered partially and remained in stage II CKD. A 58-year-old male patient on antiretroviral therapy (ART) for the last 20 years was recently changed to tenofovir-based ART. He was admitted with rhabdomyolysis and died due to sepsis-induced multi-organ dysfunction.



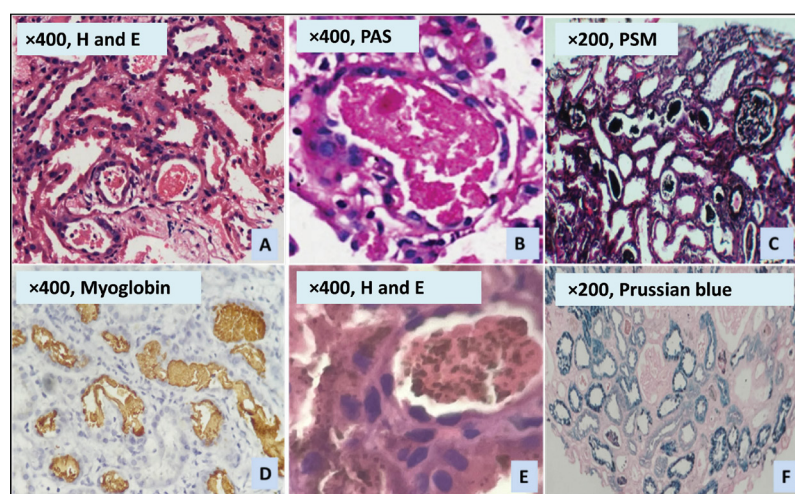

**Figure 1.** Histomorphology findings in pigment induced nephropathy. (A) Reddish granular and vermiform casts, (B) Bright magenta-coloured casts, (C) Argyrophilic intratubular casts stained with Periodic acid silver methenamine (PSM), (D) Myoglobin positive casts in immunohistochemistry, (E) Intratubular and luminal hemosiderin, (F) Intratubular and luminal hemosiderin confirmed with Pearls Prussian Blue stain (PPB).

## Discussion

Pigment nephropathy represents one of the most severe complications of rhabdomyolysis or hemolysis following the deposition of endogenous heme-containing proteins in the kidneys and causes an abrupt decline in renal function. Rhabdomyolysis results from physical, metabolic, toxic, thermal, ischaemic, and infective/inflammatory insults to muscles (3). The skeletal muscle breakdown causes the release of toxic cellular constituents, such as myoglobin, into the circulation (4). On the other hand, intravascular hemolysis occurs in idiosyncratic drug reactions, PNH, hemorrhagic fevers, and septic shock releases heme (2).

In most patients in our study, the cause of pigment nephropathy was rhabdomyolysis. Drug administration, trauma, malignant hyperthermia, and sepsis were the causative factors which is in line with other studies that reported drug abuse, trauma, strenuous exercise, and infectious diseases (1,5). One patient had snake bite-induced nephropathy. The phospholipase A2 in the snake venom causes injury to the skeletal muscle (6). Snakebite, quite common in India, was the leading cause of rhabdomyolysis in previous studies (1,7).

Exertional and traumatic rhabdomyolysis are commonly caused due to continuous contractions of the muscle compromising the capillary blood flow while the resulting muscle hypoxia leads to rhabdomyolysis (7). Two such cases in the present study match similar aetiologies detected in others (7). In addition, two patients had a history of seizures. The intense muscular activity during seizures depletes the available energy within the muscle to disrupt it (8).

Paroxysmal nocturnal hemoglobinuria is a rare disorder, with the defective Pig-A causing a triad of symptoms, namely haemolytic anemia, pancytopenia, and thrombosis, thereby causing iron deposition in the kidneys (9). In one patient each, PNH and warfarin usage led to hemolysis. Both demonstrated renal hemosiderosis, and one had AKI, correlating with previous case reports that demonstrated AKI and CKD due to PNH (9). In a study of 14 PNH patients by Ram et al, AKI was noted in six (42.8%) patients (10).

Acute kidney injury is a complex disorder with a minute elevated serum creatinine to anuric renal failure. It is often associated with severe consequences, including death (11). Surgery, trauma, and medical causes like sepsis, dehydration secondary to diarrhea, and vomiting are the most common etiological factors of AKI, requiring hemodialysis (12). Four patients with AKI in our study had vomiting and loose stools

According to previous literature, around 10%–50% of patients with rhabdomyolysis develop AKI, contributing to 5%–25% of all cases of AKI (13,14). In a retrospective study involving 126 patients with severe rhabdomyolysis,

the incidence of AKI was 58% (5). In the present study, 65% of rhabdomyolysis patients showed AKI.

Drug-induced rhabdomyolysis was the most common cause of myoglobinuric AKI. Tenofovir-induced rhabdomyolysis was seen in three HIV patients on TLE (tenofovir, lamivudine and efavirenz) regimen. Rhabdomyolysis in HIV infection could result from viral or opportunistic infections or antiretroviral drugs (15). Tenofovir resulted in myoglobinuric AKI in 5% of HIV-infected patients (16). Risk of nephrotoxicity is further increased with advanced HIV infection and other drugs—acyclovir or statins (17). CPK levels were elevated in a patient on tenofovir medication (18). All three patients in our study presented with AKI after ten days of initiation of the TLE regimen. CPK was elevated in all of these patients.

Serum CPK is the most sensitive enzyme marker of muscle injury, with values >5000 IU/L known to increase AKI risk (1). A considerable disparity in the serum CPK levels ranging from 4700–30700 IU/L was noted among our patients, which could be due to the difference in the severity of rhabdomyolysis and timing of renal biopsy. As compared to previous studies, the etiological and renal outcome in our study is shown in Table 3.

Renal biopsy findings of our patients revealed moderate and severe acute tubular necrosis (ATN) in 8 and 9 patients, respectively. Reddish beaded granule-like casts and vermiform casts were found in 10 patients; brownish casts with intra-tubular hemosiderin in three patients; granular and calcific casts in 2 each. Eosinophilic infiltration was found in 10. A comparison of renal biopsy findings is given in Table 4.

Treatment strategies for pigment nephropathy include—immediate intravenous volume repletion, prevention of myoglobin/hemoglobin cast formation, optimal crystalloid selection with urine alkalization, and haemodialysis (19,20). We provided symptomatic treatment and hemodialysis until final recovery for most patients. In addition, anti-snake venom for snakebite and anti-epileptics for those with seizures were given.

An increased risk of CKD has been demonstrated in AKI patients irrespective of their recovery (9,21,22). While 14 patients recovered and attained baseline creatinine levels in our study, two progressed to CKD, and one patient died. Of two patients with CKD, one was diabetic and had class III diabetic kidney disease, moderate IFTA, moderate to severe ATN, and high serum creatinine and creatinine phosphokinase levels. Similarly elevated serum creatinine and CPK, with stage III AKI and severe ATN, were found in the only patient who died.

In a previous study by Sakthirajan et al, five out of 46 patients progressed to CKD (1). Another study by Liapis et al illustrated full recovery and CKD in 45% each,

**Table 3.** Comparison of the etiological factors and renal outcome in our study with that of other studies

	Present study	Liapis et al	Sakthirajan et al	Jhansi et al
No of patients	17	214	46	57
Age in years	39 (13-61)	48.9 ± 18.3	40.15 ± 12.3	34.47 (17-77)
Gender	9 males, 8 females	138 males and 76 females	65% males, 35% females	49 males, 8 females
Average serum creatinine	11.65 ± 5.36 Range: 4.21 to 16.5 mg/dL	10.3 ± 15.5; Range: 1.0-45.0	7.5 ± 2.2	8.4; range= 1.7 to 20.8 (in mg/dL)
Average CPK	16,294 IU/L	16586 IU/L	2319 IU/L	2410 IU/L
Rhabdomyolysis	88.2%	100%	64%	100%
Hemolysis	11.8%	0	36%	0%
Etiological factor	<u>Rhabdomyolysis</u> Drugs=09 Trauma= 03 Malignant hyperthermia= 02 Sepsis= 1 <u>Hemolysis</u> Warfarin induced=1 PNH=1	Drug induced= 26 Trauma= 15 Intense physical activity= 3 Sepsis= 9	<u>Rhabdomyolysis</u> Snake envenomation= 10 Seizures =7 Strenuous exercise= 5 Wasp sting= 2 Rifampicin induced= 2 <u>Hemolysis</u> Rifampicin induced= 7 Sepsis= 5 Malaria= 3 Mismatched blood Transfusion= 3 PNH= 2	Snake envenomation= 12 Exertional=11 Seizures =7 Wasp sting= 5 Drug induced= 4 Sepsis= 2 Hyperpyrexia= 2
Outcome at follow-up	14= recovered 2= CKD 1=died	5= deceased 10=full recovery 9= CKD 2=dialysis dependent 1= 2 <sup>nd</sup> transplant	5= CKD 3=died with sepsis/ disseminated intravascular coagulation	Most of them returned to normal.

CPK, creatine phosphokinase; PNH, paroxysmal nocturnal hemoglobinuria; CKD, chronic kidney disease.

**Table 4.** Comparison of renal biopsy findings

	Present study	Liapis et al	Sakthirajan et al
No. of cases	17	214	46
Acute tubular injury	All	All	All
Nature of pigment casts	Reddish beaded, calcific casts, vermiform casts, reddish brown pigment casts	Pink, translucent, red, refractile brownish red	NA
Intratubular hemosiderin	17% (3)	NA	NA
Neutrophil casts	29% (5)	NA	NA
Interstitial eosinophils	58.8% (10)	25% (53)	14/46
Calcium oxalate crystals	11% (2)	20% (42)	NA
IFTA-minimal	76%	100%	NA

Numbers in parentheses represent number of cases.

IFTA, interstitial fibrosis and tubular atrophy; NA, not available.

among whom 18% died (23).

### Conclusion

A wide variety of etiological factors causing rhabdomyolysis and hemolysis result in pigment nephropathy. As seen in our study, the classic triad of symptoms and a precise diagnosis are often absent. Thorough knowledge of the etiological factors and clinicopathological presentation

and confirmation from the Immunohistochemistry results help in early detection and timely intervention.

### Limitations of the study

Our investigation is a retrospective study with a small sample size from only two centres. The non-availability of urine myoglobin and plasma-free hemoglobin values are additional limitations.

### Authors' contribution

RR and AD MHM: principal investigators of the study. RR, AD and MR: Contributed to the study design, preparation of the manuscript and final revision. RR, AD, MHM and STP: Retrieval of Data, and wrote parts of paper. RR, HR, MR: Data analysis and interpretation of the data. RR, HR, MHM and MR: Critical review of manuscript and intellectual contribution. All authors participated in preparing the final draft of the manuscript, revised the manuscript and critically evaluated the intellectual contents. All authors have read and approved the content of the manuscript and confirmed the accuracy or integrity of any part of the study.

### Conflicts of interest

The authors declare that they have no competing interests.

### Ethical issues

This retrospective study review was conducted in accord with the World Medical Association Declaration of Helsinki. The institutional ethical committee at SDM University approved all the study protocols (SDMCDS IEC No. 2021/Medical/ Pathology/S/01). Accordingly, written informed consent was taken from all participants before any intervention. Besides, ethical issues (including plagiarism, data fabrication, double publication) have been completely observed by the authors.

### Funding/Support

None.

### References

- Sakthirajan R, Dhanapriya J, Varghese A, Saravanakumar K, Dineshkumar T, Balasubramanian T, et al. Clinical profile and outcome of pigment-induced nephropathy. *Clin Kidney J.* 2018;11:348-352. doi: 10.1093/ckj/sfx121.
- Giuliani KTK, Kassianos AJ, Healy H, Gois PHF. Pigment Nephropathy: Novel Insights into Inflammation-Mediated Pathogenesis. *Int J Mol Sci.* 2019;20:1997. doi: 10.3390/ijms20081997.
- Zager RA, Burkhart K. Myoglobin toxicity in proximal human kidney cells: roles of Fe, Ca<sup>2+</sup>, H<sub>2</sub>O<sub>2</sub>, and terminal mitochondrial electron transport. *Kidney Int.* 1997;51:728-38. doi: 10.1038/ki.1997.104.
- Gois PHF, Canale D, Volpini RA, Ferreira D, Veras MM, Andrade-Oliveira V, et al. Allopurinol attenuates rhabdomyolysis-associated acute kidney injury: Renal and muscular protection. *Free Radic Biol Med.* 2016;101:176-189. doi: 10.1016/j.freeradbiomed.2016.10.012.
- Rodríguez E, Soler MJ, Rap O, Barrios C, Orfila MA, Pascual J. Risk factors for acute kidney injury in severe rhabdomyolysis. *PLoS One.* 2013;8:e82992. doi: 10.1371/journal.pone.0082992.
- Vikrant S, Jaryal A, Parashar A. Clinicopathological spectrum of snake bite-induced acute kidney injury from India. *World J Nephrol.* 2017;6:150-161. doi: 10.5527/wjn.v6.i3.150.
- JansiPrema KS, Kurien AA. Etiological Spectrum and Histopathological Diagnosis of Rhabdomyolysis Associated Myoglobin Cast Nephropathy in South India. *Indian J Nephrol.* 2021;31:22-26. doi: 10.4103/ijn.IJN\_383\_19.
- Wang L, Hong S, Huang H, Yang M. Rhabdomyolysis following status epilepticus with hyperuricemia: A case report and literature review. *Medicine (Baltimore).* 2018;97:e11281. doi: 10.1097/MD.00000000000011281.
- Hussain S, Qureshi A, Kazi J. Renal involvement in paroxysmal nocturnal hemoglobinuria. *Nephron Clin Pract.* 2013;123:28-35. doi: 10.1159/000351345
- Ram R, Adiraju KP, Gudithi S, Dakshinamurthy KV. Renal Manifestations in Paroxysmal Nocturnal Hemoglobinuria. *Indian J Nephrol.* 2017;27:289-93. doi: 10.4103/0971-4065.205201
- Mehta RL, Pascual MT, Soroko S, Savage BR, Himmelfarb J, Ikizler TA, et al; Program to Improve Care in Acute Renal Disease. Spectrum of acute renal failure in the intensive care unit: the PICARD experience. *Kidney Int.* 2004;66:1613-21. doi: 10.1111/j.1523-1755.2004.00927.x.
- Abreo K, Moorthy AV, Osborne M. Changing patterns and outcome of acute renal failure requiring hemodialysis. *Arch Intern Med.* 1986;146:1338-41.
- Huerta-Alardín AL, Varon J, Marik PE. Bench-to bedside review: Rhabdomyolysis -- an overview for clinicians. *Crit Care.* 2005;9:158-69. doi: 10.1186/cc2978.
- Visweswaran P, Guntupalli J. Rhabdomyolysis. *Crit Care Clin.* 1999;15:415-28. doi: 10.1016/s0749-0704(05)70061-0.
- Prabahar MR, Jain M, Chandrasekaran V, Indhumathi E, Soundararajan P. Primary HIV infection presenting as non-traumatic rhabdomyolysis with acute renal failure. *Saudi J Kidney Dis Transpl.* 2008;19:636-42.
- Gameiro J, Agapito Fonseca J, Jorge S, Lopes JA. Acute kidney injury in HIV-infected patients: a critical review. *HIV Med.* 2019;20:77-87. doi: 10.1111/hiv.12685.
- Crum-Cianflone N, Ganesan A, Teneza-Mora N, Riddle M, Medina S, Barahona I, et al. Prevalence and factors associated with renal dysfunction among HIV-infected patients. *AIDS Patient Care STDS.* 2010;24:353-60. doi: 10.1089/apc.2009.0326.
- Shere-Wolfe KD, Verley JR. Marked elevation of the creatine phosphokinase level in a patient receiving tenofovir. *Clin Infect Dis.* 2002;35:1137. doi: 10.1086/343747.
- Holt S, Moore K. Pathogenesis of renal failure in rhabdomyolysis: the role of myoglobin. *Exp Nephrol.* 2000;8:72-6. doi: 10.1159/000020651.
- Cervellin G, Comelli I, Lippi G. Rhabdomyolysis:

- historical background, clinical, diagnostic and therapeutic features. *Clin Chem Lab Med.* 2010;48:749-56. doi: 10.1515/CCLM.2010.151.
21. Tracz MJ, Alam J, Nath KA. Physiology and pathophysiology of heme: implications for kidney disease. *J Am Soc Nephrol.* 2007;18:414-20. doi: 10.1681/ASN.2006080894.
  22. Qian Q, Nath KA, Wu Y, Daoud TM, Sethi S. Hemolysis and acute kidney failure. *Am J Kidney Dis.* 2010;56:780-4. doi: 10.1053/j.ajkd.2010.03.025.
  23. Liapis H, Boils C, Hennigar R, Silva F. Myoglobin casts in renal biopsies: immunohistochemistry and morphologic spectrum. *Hum Pathol.* 2016;54:25-30. doi: 10.1016/j.humpath.2016.02.026.

**Copyright** © 2022 The Author(s); Published by Society of Diabetic Nephropathy Prevention. This is an open-access article distributed under the terms of the Creative Commons Attribution License (<http://creativecommons.org/licenses/by/4.0>), which permits unrestricted use, distribution, and reproduction in any medium, provided the original work is properly cited.